LE DÉTAIL D'UN NERF



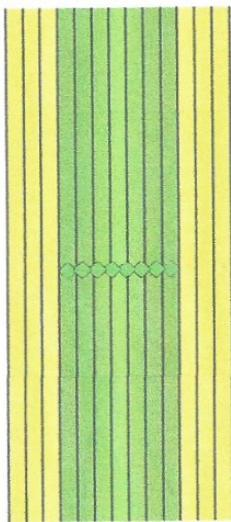

Nerf composé de fibres nerveuses «normales»



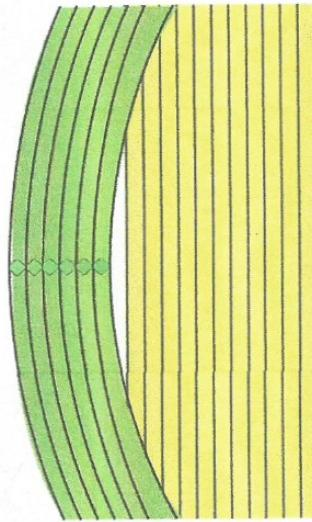

Nerf sorti de sa gaine



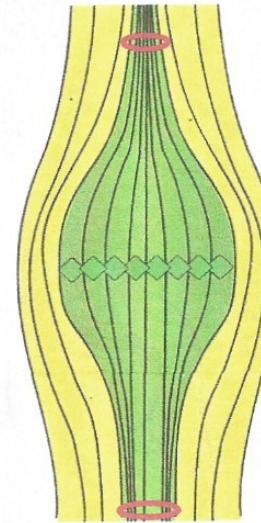

Nerf et présence de 2 pincements